

# DIAGNOSTIC ULTRASOUND

4TH EDITION



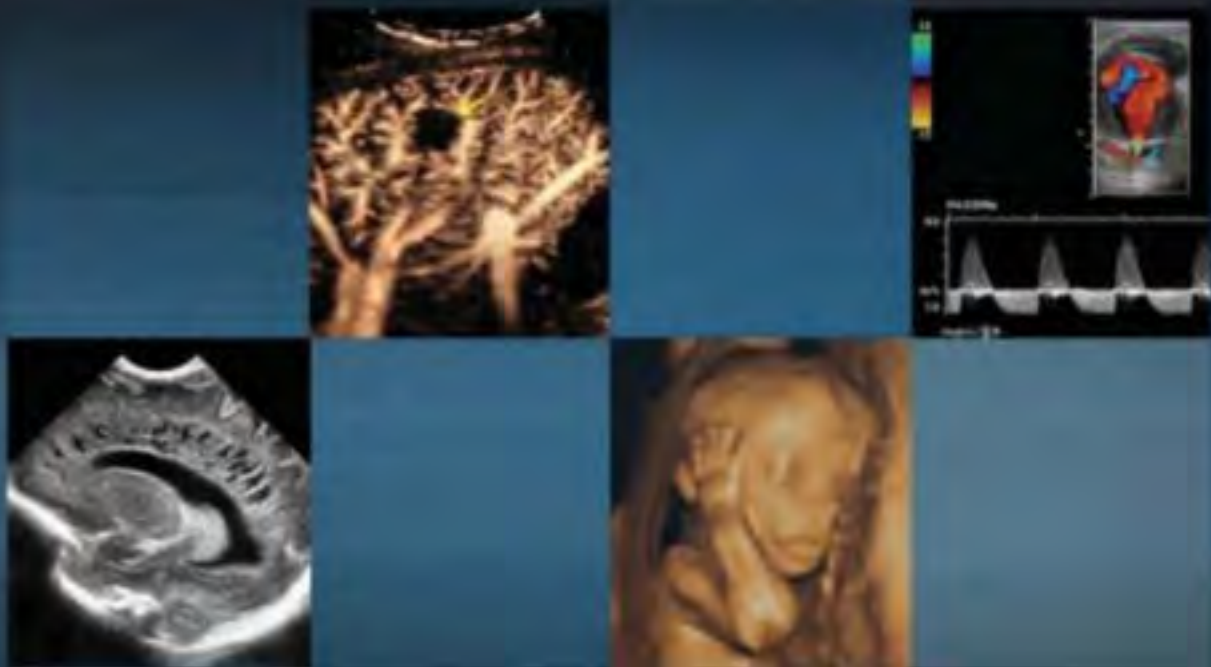

Carol M. Rumack  
Stephanie R. Wilson  
J. William Charboneau  
Deborah Levine

# Contents

## Volume 1

### Part I PHYSICS

- Chapter 1 Physics of Ultrasound, 2  
*Christopher R. B. Merritt*
- Chapter 2 Biologic Effects and Safety, 34  
*J. Brian Fowlkes and Christy K. Holland*
- Chapter 3 Contrast Agents for Ultrasound, 53  
*Peter N. Burns*

### Part II ABDOMINAL, PELVIC, AND THORACIC SONOGRAPHY

- Chapter 4 The Liver, 78  
*Stephanie R. Wilson and Cynthia E. Withers*
- Chapter 5 The Spleen, 146  
*Patrick M. Vos, John R. Mathieson, and Peter L. Cooperberg*
- Chapter 6 The Biliary Tree and Gallbladder, 172  
*Korosh Khalili and Stephanie R. Wilson*
- Chapter 7 The Pancreas, 216  
*Philip Ralls*
- Chapter 8 The Gastrointestinal Tract, 261  
*Stephanie R. Wilson*
- Chapter 9 The Kidney and Urinary Tract, 317  
*Mitchell Tublin, Wendy Thurston, and Stephanie R. Wilson*
- Chapter 10 The Prostate, 392  
*Ants Toi*
- Chapter 11 The Adrenal Glands, 429  
*Amit R. Ahuja, Wendy Thurston, and Stephanie R. Wilson*
- Chapter 12 The Retroperitoneum, 447  
*Raymond E. Bertino, Nathan A. Saucier, and Daryl J. Barth*
- Chapter 13 Dynamic Ultrasound of Hernias of the Groin and Anterior Abdominal Wall, 486  
*A. Thomas Stavros and Cynthia T. Rapp*
- Chapter 14 The Peritoneum, 524  
*Anthony E. Hanbidge and Stephanie R. Wilson*

- Chapter 15 Gynecology, 547  
*Shia Salem*
- Chapter 16 Ultrasound-Guided Biopsy of Abdomen and Pelvis, 613  
*Thomas Atwell, J. William Charboneau, John McGahan, and Carl C. Reading*
- Chapter 17 Organ Transplantation, 639  
*Derek Muradali and Tanya Chawla*

### Part III SMALL PARTS, CAROTID ARTERY, AND PERIPHERAL VESSEL SONOGRAPHY

- Chapter 18 The Thyroid Gland, 708  
*Luigi Solbiati, J. William Charboneau, Carl C. Reading, E. Meridith James, and Ian D. Hay*
- Chapter 19 The Parathyroid Glands, 750  
*Bonnie J. Huppert and Carl C. Reading*
- Chapter 20 The Breast, 773  
*A. Thomas Stavros*
- Chapter 21 The Scrotum, 840  
*Brian Gorman*
- Chapter 22 The Rotator Cuff, 878  
*Marnix T. van Holsbeeck, Dzung Vu, and J. Antonio Bouffard*
- Chapter 23 The Tendons, 902  
*Bruno D. Fornage, Didier H. Touche, and Beth S. Edeiken-Monroe*
- Chapter 24 Musculoskeletal Interventions, 935  
*Ronald S. Adler*
- Chapter 25 The Extracranial Cerebral Vessels, 948  
*Edward I. Bluth and Barbara A. Carroll*
- Chapter 26 The Peripheral Arteries, 998  
*Joseph F. Polak and Jean M. Alessi-Chinetti*
- Chapter 27 The Peripheral Veins, 1023  
*Amy Symons Ettore and Bradley D. Lewis*

## Volume 2

**Part IV OBSTETRIC SONOGRAPHY**

- Chapter 28** Overview of Obstetric Imaging, 1040  
*Deborah Levine*
- Chapter 29** Bioeffects and Safety of Ultrasound in Obstetrics, 1061  
*Jacques S. Abramowicz*
- Chapter 30** The First Trimester, 1072  
*Clifford S. Levi and Edward A. Lyons*
- Chapter 31** Chromosomal Abnormalities, 1119  
*Bryann Bromley and Beryl Benacerraf*
- Chapter 32** Multifetal Pregnancy, 1145  
*Tejas S. Mehta*
- Chapter 33** The Fetal Face and Neck, 1166  
*Ana Lourenco and Judy Estroff*
- Chapter 34** The Fetal Brain, 1197  
*Ants Toi and Deborah Levine*
- Chapter 35** The Fetal Spine, 1245  
*Eric E. Sauerbrei*
- Chapter 36** The Fetal Chest, 1273  
*Rola Shaheen and Deborah Levine*
- Chapter 37** The Fetal Heart, 1294  
*Elizabeth R. Stamm and Julia A. Drose*
- Chapter 38** The Fetal Abdominal Wall and Gastrointestinal Tract, 1327  
*Jodi F. Abbott*
- Chapter 39** The Fetal Urogenital Tract, 1353  
*Katherine W. Fong, Julie E. Robertson, and Cynthia V. Maxwell*
- Chapter 40** The Fetal Musculoskeletal System, 1389  
*Phyllis Glanc, David Chitayat, and Sheila Unger*
- Chapter 41** Fetal Hydrops, 1424  
*Deborah Levine*
- Chapter 42** Fetal Measurements: Normal and Abnormal Fetal Growth, 1455  
*Carol B. Benson and Peter M. Doubilet*
- Chapter 43** Fetal Surveillance: Doppler Assessment of Pregnancy and Biophysical Profile, 1472  
*Maryam Rivaz, Norman L. Meyer, Rebecca A. Uhlmann, and Giancarlo Mari*
- Chapter 44** Sonographic Evaluation of the Placenta, 1499  
*Thomas D. Shipp*

- Chapter 45** Cervical Ultrasound and Preterm Birth, 1527  
*Wendy L. Whittle, Katherine W. Fong, and Rory Windrim*

- Chapter 46** Ultrasound-Guided Invasive Fetal Procedures, 1543  
*Benjamin Hamar*

**Part V PEDIATRIC SONOGRAPHY**

- Chapter 47** Neonatal and Infant Brain Imaging, 1558  
*Carol M. Rumack and Julia A. Drose*
- Chapter 48** Doppler Sonography of the Neonatal and Infant Brain, 1637  
*George A. Taylor*
- Chapter 49** Doppler Sonography of the Brain in Children, 1654  
*Dorothy I. Bulas and Joanna J. Seibert*
- Chapter 50** The Pediatric Head and Neck, 1690  
*Beth M. Kline-Fath*
- Chapter 51** The Pediatric Spinal Canal, 1733  
*Carol E. Barnewolt and Carol M. Rumack*
- Chapter 52** The Pediatric Chest, 1768  
*Chetan Chandulal Shah and S. Bruce Greenberg*
- Chapter 53** The Pediatric Liver and Spleen, 1800  
*Sara M. O'Hara*
- Chapter 54** The Pediatric Kidney and Adrenal Glands, 1845  
*Diane S. Babcock and Heidi B. Patriquin*
- Chapter 55** The Pediatric Gastrointestinal Tract, 1891  
*Susan D. John and Caroline Hollingsworth*
- Chapter 56** Pediatric Pelvic Sonography, 1925  
*Henrietta Kotlus Rosenberg and Humaira Chaudhry*
- Chapter 57** The Pediatric Hip and Musculoskeletal Ultrasound, 1982  
*Leslie E. Grissom and H. Theodore Harcke*
- Chapter 58** Pediatric Interventional Sonography, 2006  
*Neil D. Johnson and William Shiels*

# Online Video Contents

## Chapter 4 The Liver

*Stephanie R. Wilson and Cynthia E. Withers*

- Video 4-1 Sagittal sweep of normal liver parenchyma and porta hepatis structures
- Video 4-2 Subcostal oblique sweep through a normal liver, hepatic veins, portal veins, gallbladder, and pancreas
- Video 4-3 Geographic fatty infiltration
- Video 4-4 Rapidly perfusing hemangioma (contrast-enhanced ultrasound with maximum-intensity projection)
- Video 4-5 Classic focal nodular hyperplasia on contrast-enhanced ultrasound
- Video 4-6 Classic hepatic adenoma on contrast-enhanced ultrasound with maximum-intensity projection
- Video 4-7 Classic hepatocellular carcinoma
- Video 4-8 Classic colorectal metastasis

## Chapter 7 The Pancreas

*Phillip Ralls*

- Video 7-1 Acute pancreatitis with perirenal and retroperitoneal inflammation
- Video 7-2 Acute pancreatitis with inflammation, acute fluid collection, and heterogeneous pancreas
- Video 7-3 Chronic pancreatitis with dilated pancreatic duct and multiple intraductal stones
- Video 7-4 Chronic pancreatitis with color comet-tail artifact highlighting parenchymal calcifications
- Video 7-5 Pancreatic carcinoma with small, cystic area
- Video 7-6 Pancreatic carcinoma encases and narrows superior mesenteric artery
- Video 7-7 Mucinous cystic neoplasm, tail of pancreas
- Video 7-8 Small, nonhyperfunctioning pancreatic endocrine tumor

## Chapter 8 The Gastrointestinal Tract

*Stephanie R. Wilson*

- Video 8-1 Carcinoid tumor of ileum
- Video 8-2 A Crohn's complication: stricture
  - B Hyperemia
- Video 8-3 A Contrast-enhanced ultrasound (CEUS), cross-sectional image, to determine activity of Crohn's disease
  - B CEUS, long-axis image
- Video 8-4 Crohn's complication: stricture with exaggerated and dysfunctional peristalsis
- Video 8-5 A Crohn's complication: incomplete mechanical small bowel obstruction (cross-sectional view)
  - B Crohn's complication: incomplete mechanical small bowel obstruction (long-axis view)
- Video 8-6 Crohn's complication: enterovesical fistula
- Video 8-7 Paralytic ileus

## Chapter 13 Dynamic Ultrasound of Hernias of the Groin and Anterior Abdominal Wall

*A. Thomas Stavros and Cynthia T. Rapp*

- Video 13-1 Direct inguinal hernia
- Video 13-2 Large, indirect inguinal hernia

- Video 13-3 Fat-containing indirect inguinal hernia
- Video 13-4 Large, fat-containing indirect inguinal hernia
- Video 13-5 Small, fat-containing indirect inguinal hernia
- Video 13-6 Change in hernia contents during Valsalva maneuver
- Video 13-7 Large, wide necked, fat-, bowel-, and fluid-containing direct inguinal hernia
- Video 13-8 Partially reducible indirect inguinal hernia containing fat and bowel
- Video 13-9 Nonreducible fat-containing epigastric linea alba hernia
- Video 13-10 Fat-containing indirect inguinal hernia during compression maneuver
- Video 13-11 Bilateral inguinal hernias
- Video 13-12 Fat-containing direct left inguinal hernia
- Video 13-13 Large, fat-containing indirect inguinal hernia
- Video 13-14 Fat-containing femoral hernia
- Video 13-15 Moderate-sized right femoral hernia
- Video 13-16 Bilateral femoral hernias
- Video 13-17 Moderate-sized, fat-containing, nonreducible left spigelian hernia
- Video 13-18 Large, fat- and bowel-containing, incompletely reducible spigelian hernia
- Video 13-19 Diastasis recti abdominis
- Video 13-20 Small, fat-containing, nonreducible epigastric linea alba hernia
- Video 13-21 Two adjacent, moderate-sized, fat-containing, incompletely reducible epigastric linea alba hernias
- Video 13-22 Moderate-sized, fat-containing, reducible incisional hernia
- Video 13-23 Two adjacent, moderate-sized, fat-containing incisional hernias
- Video 13-24 Femoral hernia, with fat, partially reducible; indirect inguinal hernia with fat, partially reducible
- Video 13-25 Bilateral indirect and bilateral direct inguinal hernias: "pantaloons" hernias
- Video 13-26 Six hernias
  - A. Two fat-containing hernias, left reducible femoral and left indirect inguinal hernia
  - B. Moderate-sized, fat-containing, reducible right femoral hernia
  - C. Moderate-sized, fat-containing, incompletely reducible left indirect inguinal hernia
  - D. Small, fat-containing indirect inguinal hernia
  - E. Two moderate-sized, fat-containing, incompletely reducible incisional hernias
- Video 13-27 Large, fat- and bowel-containing, recurrent inguinal hernia
- Video 13-28 Moderate-sized, fat-containing, reducible recurrent inguinal hernia
- Video 13-29 Small, fat-containing, reducible recurrent inguinal hernia
- Video 13-30 Strangulated right femoral hernia
- Video 13-31 Round ligament and inguinal canal (canal of Nuck) in a female

## Chapter 18 The Thyroid Gland

*Luigi Solbiati, J. William Charboneau, Carl C. Reading, E. Meridith James and Ian D. Hay*

- Video 18-1 Colloid cysts
- Video 18-2 Honeycomb pattern of benign nodule
- Video 18-3 Adenoma
- Video 18-4 Papillary carcinoma: fine calcifications
- Video 18-5 Papillary carcinoma: coarse and fine calcifications
- Video 18-6 Fine-needle aspiration
- Video 18-7 Hashimoto's thyroiditis

## Chapter 19 The Parathyroid Glands

*Bonnie J. Huppert and Carl C. Reading*

- Video 19-1 Small, 5-mm parathyroid adenoma
- Video 19-2 A Diffuse bilateral parathyroid gland hyperplasia posterior to thyroid
  - B Superior and inferior parathyroid gland enlargement posterior to thyroid
- Video 19-3 Left superior parathyroid adenoma posterior to thyroid
- Video 19-4 Inferior parathyroid adenoma adjacent to lower pole of thyroid
- Video 19-5 Ectopic superior parathyroid adenoma along cervical spine posteriorly
- Video 19-6 Ectopic intrathyroid parathyroid adenoma with typical vascularity
- Video 19-7 Ectopic parathyroid adenoma in left carotid sheath posterior to jugular vein
- Video 19-8 Small parathyroid adenoma, deep to left lobe thyroid, missed in multinodular thyroid
- Video 19-9 A Small, highly hypoechoic, right inferior parathyroid adenoma (longitudinal view)
  - B Small, highly hypoechoic, right inferior parathyroid adenoma (transverse view)
- Video 19-10 A Biopsy of ectopic intrathyroid parathyroid adenoma
  - B Biopsy of ectopic parathyroid adenoma within left carotid sheath

## Chapter 21 The Scrotum

*Brian Gorman*

- Video 21-1 Atrophic testis
- Video 21-2 Epidermoid cyst
- Video 21-3 Varicocele in patient performing a Valsalva maneuver, with color Doppler
- Video 21-4 Postvasectomy appearance of epididymis and vas deferens
- Video 21-5 "Dancing megasperm," postvasectomy image of scrotum
- Video 21-6 Acute orchitis; color Doppler ultrasound shows increased flow in left testis
- Video 21-7 Inferior traumatic rupture, tunica albuginea, hematoma in testis, and extrusion of seminiferous tubules

## Chapter 22 The Rotator Cuff

*Marnix T. van Hosbeek, Dzung Vu, and J. Antonio Bouffard*

- Video 22-1 Supraspinatus tendon anisotropy

## Chapter 24 Musculoskeletal Interventions

*Ronald S. Adler*

- Video 24-1 Contrast effect
- Video 24-2 Injection of calcific tendinosis

- Video 24-3 Autologous blood injection of 50-year-old woman with lateral epicondylitis

## Chapter 26 The Peripheral Arteries

*Joseph F. Polak and Jean M. Alessi-Chinetti*

- Video 26-1 Color Doppler showing aliasing in proximal superficial femoral artery
- Video 26-2 Arteriovenous fistula between common femoral vein (*blue*) and common femoral artery (*red*)
- Video 26-3 Femoral artery pseudoaneurysm
- Video 26-4 No flow in covered stent in popliteal artery but flow at attachment point (type 1 endoleak)
- Video 26-5 Femoral pseudoaneurysm during thrombin injection
- Video 26-6 Femoral pseudoaneurysm during performance of thrombin injection

## Chapter 27 The Peripheral Veins

*Amy Symons Ettore and Bradley D. Lewis*

- Video 27-1 Normal complete venous compression
- Video 27-2 Slow echogenic rouleaux blood flow within subclavian vein
- Video 27-3 Slow echogenic rouleaux blood flow within popliteal vein
- Video 27-4 Acute hypoechoic deep venous thrombosis
- Video 27-5 Acute deep venous thrombosis
- Video 27-6 Chronic deep venous thrombosis popliteal vein
- Video 27-7 Chronic deep venous thrombosis in internal jugular vein
- Video 27-8 Venous insufficiency
- Video 27-9 Incompetent perforating vein
- Video 27-10 Catheter-induced deep venous thrombosis
- Video 27-11 Mobile deep venous thrombosis

## Chapter 28 Overview of Obstetric Imaging

*Deborah Levine*

- Video 28-1 Sagittal view of uterus with 17-week gestational age fetus in cephalic presentation
- Video 28-2 Normal intracranial anatomy at 19 weeks' gestation
- Video 28-3 Four-chamber view of beating fetal heart
- Video 28-4 Normal fetal kidneys and lumbosacral spine
- Video 28-5 Umbilical arteries and bladder

## Chapter 30 The First Trimester

*Clifford S. Levi and Edward A. Lyons*

- Video 30-1 Normal embryonic cardiac activity
- Video 30-2 Embryonic demise
- Video 30-3 Calcified yolk sac, embryo without cardiac activity
- Video 30-4 Ruptured ectopic pregnancy
- Video 30-5 Cesarean section implantation

## Chapter 31 Chromosomal Abnormalities

*Bryann Bromley and Beryl Benacerraf*

- Video 31-1 Nuchal translucency
- Video 31-2 Cystic hygroma
- Video 31-3 Echogenic bowel

## Chapter 32 Multifetal Pregnancy

*Tejas S. Mehta*

- Video 32-1 Diamniotic dichorionic twins at 11 weeks
- Video 32-2 Diamniotic monochorionic twins in first trimester

- Video 32-3 Sextuplet pregnancy in IVF patient  
 Video 32-4 “Twin peak” sign  
 Video 32-5 Diamniotic monochorionic twin at 19 weeks  
 Video 32-6 Twin-twin transfusion syndrome, polyhydramnios  
 Video 32-7 Twin-twin transfusion syndrome, one twin high in uterus, one floating twin in polyhydramnios sac  
 Video 32-8 Thoraco-omphalopagus conjoined twins

### Chapter 34 The Fetal Brain *Ants Toi and Deborah Levine*

- Video 34-1 Choroid plexus fills ventricles, normal-appearing frontal horns and cavum of septum pellucidum  
 Video 34-2 Occipital horns in “owl’s eye” view; thalamus; hypoechoic corpus callosum connecting hemispheres above cavum septum pellucidum (CSP); anterior frontal horns (coronal)  
 Video 34-3 Corpus callosum above cavum septum pellucidum (CSP) (sagittal midline)  
 Video 34-4 Bilateral choroid plexus cysts (axial)  
 Video 34-5 Bilateral ventriculomegaly (axial)  
 Video 34-6 Typical Chiari II cranial findings with neural tube defect (axial)  
 Video 34-7 Agenesis of corpus callosum (axial)  
 Video 34-8 Agenesis of corpus callosum (sagittal)

### Chapter 35 The Fetal Spine *Eric E. Sauerbrei*

- Video 35-1 Myelomeningocele  
 Video 35-2 Sacrococcygeal teratoma

### Chapter 36 The Fetal Chest *Rola Shaheen and Deborah Levine*

- Video 36-1 Congenital cystic adenomatoid malformation  
 Video 36-2 Small pleural effusion at 16 weeks’ gestational age  
 Video 36-3 Left-sided congenital diaphragmatic hernia at 32 weeks’ gestational age (transverse view)  
 Video 36-4 Left-sided congenital diaphragmatic hernia at 32 weeks’ gestational age (sagittal view)  
 Video 36-5 Large left-sided congenital diaphragmatic hernia with large amount of liver in chest  
 Video 36-6 Right-sided congenital diaphragmatic hernia

### Chapter 37 The Fetal Heart *Elizabeth R. Stamm and Julia A. Drose*

- Video 37-1 Normal apical four-chamber view  
 Video 37-2 Normal subcostal four-chamber view  
 Video 37-3 Normal appearance of aorta and pulmonary arteries  
 Video 37-4 Normal appearance of aorta and pulmonary arteries  
 Video 37-5 Short-axis views of ventricles  
 Video 37-6 Three-vessel view of fetal heart  
 Video 37-7 Gray scale of aortic arch  
 Video 37-8 Color Doppler of aortic arch  
 Video 37-9 Overriding aorta in fetus with tetralogy of Fallot

### Chapter 38 The Fetal Abdominal Wall and Gastrointestinal Tract *Jodi F. Abbott*

- Video 38-1 Echogenic bowel  
 Video 38-2 Duplication cyst at 21 weeks  
 Video 38-3 Gastroschisis at 26 weeks

### Chapter 39 The Fetal Urogenital Tract *Katherine W. Fong, Julie E. Robertson, and Cynthia V. Maxwell*

- Video 39-1 Perirenal urinoma  
 Video 39-2 Dilated penile urethra  
 Video 39-3 Bilateral adnexal cysts

### Chapter 40 The Fetal Musculoskeletal System *Phyllis Glanc, David Chitayat, and Sheila Unger*

- Video 40-1 Thanatophoric dysplasia  
 Video 40-2 Clubfeet at 21 weeks

### Chapter 41 Fetal Hydrops *Deborah Levine*

- Video 41-1 Fetal abdomen at 30 weeks’ gestational age in fetus with ascites (transverse view)  
 Video 41-2 Fetal thorax with bilateral pleural effusions (transverse view)  
 Video 41-3 Small pericardial effusion in fetus with poorly contractile heart  
 Video 41-4 Anasarca in fetus with congenital cystic adenomatoid malformation  
 Video 41-5 Middle cerebral artery Doppler studies

### Chapter 43 Fetal Surveillance: Doppler Assessment of Pregnancy and Biophysical Profile *Maryam Rivaz, Norman L. Meyer, Rebecca A. Uhlmann, and Giancarlo Mari*

- Video 43-1 Fetal breathing movements  
 Video 43-2 Fetal motion  
 Video 43-3 Fetal tone

### Chapter 44 Sonographic Evaluation of the Placenta *Thomas D. Shipp*

- Video 44-1 Placental lake  
 Video 44-2 Placenta increta  
 Video 44-3 Placenta percreta  
 Video 44-4 Placental infarctions  
 Video 44-5 Circumvallate placenta  
 Video 44-6 Vasa previa

### Chapter 45 Cervical Ultrasound and Preterm Birth *Wendy L. Whittle, Katherine W. Fong, and Rory C. Windrim*

- Video 45-1 Open cervix, membranes bulging through cervix into vagina; sludge in amniotic fluid

### Chapter 46 Ultrasound-Guided Invasive Fetal Procedures *Benjamin Hamar*

- Video 46-1 Amniocentesis needle being withdrawn from amniotic fluid cavity

### Chapter 47 Neonatal and Infant Brain Imaging *Carol M. Rumack and Julia A. Drose*

- Video 47-1 Chiari II malformation (axial view)  
 Video 47-2 Chiari II malformation, (coronal view)

- Video 47-3 Chiari II malformation, pointed frontal and large occipital horn; partial absence of corpus callosum
- Video 47-4 Tethered cord in patient with Chiari II malformation
- Video 47-5 Absence of cavum septi pellucidi
- Video 47-6 A Right subependymal, intraventricular, and right frontal intraparenchymal hemorrhages
  - B Right subependymal caudothalamic groove hemorrhage and intraventricular fragmented clot
- Video 47-7A Cisterna magna clot through mastoid fontanelle
  - B Acute intraventricular echogenic blood in third and fourth ventricle and cisterna magna
- Video 47-8A Bilateral intraventricular hemorrhage and intraparenchymal hemorrhage in right parieto-occipital region
  - B Acute highly echogenic hemorrhage formed a cast in lateral ventricle and obscures ventricular walls
  - C Intraventricular hemorrhage
- Video 47-9A Cystic periventricular leukomalacia
  - B Cystic periventricular leukomalacia is extensive in frontal, parietal, and occipital parenchyma
- Video 47-10A Cytomegalovirus
  - B Multiple focal calcifications cause by cytomegalovirus and a subependymal cyst
  - C Ventricular septation caused by cytomegalovirus

## Chapter 52 The Pediatric Chest

*Chetan Chandulal Shah and S. Bruce Greenberg*

- Video 52-1 Moving septations within pleural fluid
- Video 52-2 Hemidiaphragmatic motion in an infant
- Video 52-3 Hemidiaphragmatic movement in healthy 31-month-old child
- Video 52-4 Hemidiaphragmatic paralysis in an infant after cardiac surgery

## Chapter 57 The Pediatric Hip and Musculoskeletal Ultrasound

*Leslie E. Grissom and H. Theodore Harcke*

- Video 57-1 Normal coronal/flexion view, midacetabulum
- Video 57-2 Normal coronal/flexion view, posterior lip

- Video 57-3 Subluxation, coronal/flexion view, midacetabulum
- Video 57-4 Dislocatable hip, coronal/flexion view, midacetabulum
- Video 57-5 Dislocatable hip, coronal/flexion view, posterior lip
- Video 57-6 Normal transverse/flexion view
- Video 57-7 Subluxation, transverse/flexion view
- Video 57-8 Dislocation, transverse/flexion view

## Chapter 58 Pediatric Interventional Sonography

*Neil D. Johnson and William Shiels*

- Video 58-1 Peripherally inserted central catheter line placement
- Video 58-2 Aspiration of heavily blood-stained abdominal fluid with floating debris
- Video 58-3 Aspiration of heavily blood-stained abdominal fluid with floating debris
- Video 58-4 Appendiceal abscess with catheter touching fecalith
- Video 58-5 Gaucher rib biopsy
- Video 58-6 Gaucher rib osteomyelitis drain catheter being advanced
- Video 58-7 Gaucher rib before biopsy shows pus and displaceable rib
- Video 58-8 Juvenile rheumatoid arthritis, tendon sheath steroid injection